THE THE RESERVENCE OF THE PARTY OF THE PARTY

EUROPEAN JOURNAL OF PHARMACEUTICAL AND MEDICAL RESEARCH

www.ejpmr.com

Case Study
ISSN 2394-3211
EJPMR

KAWASAKI DISEASE: CASE OF 12 YEARS OLD MALE PAEDIATRIC PATIENT WITH RARE MULTISYSTEM INFLAMMATORY DISEASE

Dr. Zahra Fadaeian*1 and Dr. Manoochehr Fadaeian2

¹Pharm D, Acharya & BM Reddy College of Pharmacy, Bengaluru. ²Department of Chemistry, Islamic Azad University, Qom, Iran.

*Corresponding Author: Dr. Zahra Fadaeian

Pharm D, Acharya & BM Reddy College of Pharmacy, Bengaluru.

Article Received on 26/04/2021

Article Revised on 16/05/2021

Article Accepted on 06/06/2021

ABSTRACT

Kawasaki disease is an acute multisystem inflammatory disease of blood vessels This disease will commonly affects infants and young children. The disease may be characterized by a high fever, inflammation of the mucous membranes of the mouth and throat, a reddish skin rash, and lymphadenopathy. In most children may experience symptoms such as irritability, diarrhea, vomiting, coughing, arthritis, pain and swelling. Other associated abnormalities may include hepatosplenomegaly, aseptic meningitis, otitis media. However, in many cases around 50% the child will experience heart involvement inflammation of arteries that transport blood to heart muscle (coronary arteritis), associated bulging of the walls may develop myocarditis, which is associated with a tachycardia, decreased lower heart chamber functioning, heart involvement may include pericarditis, a aortic or mitral valve insufficiency due to the linkage. In severe cases impaired ability of the heart to effectively pump blood to the lungs and the rest of the body. This damages can leads to heart failure. This complication is inflammation of arteries that provide oxygen-rich blood to heart muscle (coronary arteritis) and possible weakening, widening (dilation), and bulging (aneurysms) of affected arterial walls. Dilation and aneurysm formation occur in approximately 3 to 20 % of patients.

In severe cases, complications may include the development of blood clots in the ballooned area with obstruction of blood flow, bursting (rupture) of an aneurysm.

KEYWORDS: Kawasaki disease, (Cardiac) MRI, Coronary aneurysm, Cardiac imaging, (IVIG), coronary artery lesion.

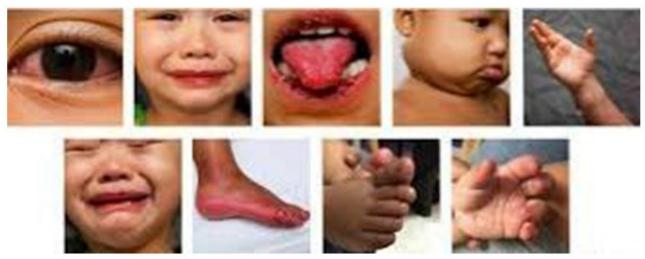

Fig 1: Clinical presentation of disease.

1. INTRODUCTION

Kawasaki disease extremely rare case which most frequently affects children five years of age or younger.

In extremely rare cases, Kawasaki disease may occur during adolescence or adulthood. It is an acute

www.ejpmr.com Vol 8, Issue 7, 2021. ISO 9001:2015 Certified Journal 542

multisystem inflammatory disease of blood vessels and other part of body.

The disease may be characterized by a high fever, inflammation of the mucous membranes of the mouth and throat, reddish skin rash, and lymphadenopathy. Other associated abnormalities may include hepatosplenomegaly, aseptic meningitis, otitis media.

United States is approximately 25/100,000 children under 5 years of age.

in Uk, the **incidence** has been estimated at approximately 8/100,000 children < 5 years of age.

in Japan, the **incidence** has been estimated at approximately 250/100,000 children < 5 years of age.

in India, the **incidence** has been estimated **incidence rate** for KD is 322 per 100,000 children <5 years.

In Islamic Republic of **Iran** has been estimated **incidence rate** for KD is 50 cases presented in children <5 years.

It affects between 8 and 67 per 100,000 people under the age of 5 in world has suffer from Kawasaki disease.

This condition can affect people of any age, but symptoms usually appear under the age of 5. It affects more in men than women(ratio is 2:1). About half of patients experience inflammatory disease of blood vessels and cardiac complication.

In the early 1960s, Japanese pediatrician Tomisaku Kawasaki, who first described it. today this disease is called as Kawasaki disease.

The course of the disease can be divided into three clinical phases

acute febrile phase

This phase is usually lasts for 1 to 2 weeks, is characterized by fever, conjunctival injection, erythema of the oral mucosa, swelling of the hands and feet, rash, cervical adenopathy, aseptic meningitis, diarrhea, and hepatic dysfunction, Coronary arteritis, aneurysms, Myocarditis, pericardial effusion

\$ sub acute phase

The sub acute phase begins when fever, rash, and lymphadenopathy resolve at about one to two weeks after the onset of fever, anorexia, and conjunctival injection persist. Desquamation of the fingers and toes and thrombocytosis are seen during this stage, which lasts about four weeks after the onset of fever. Coronary artery, aneurysms, the risk for sudden death is highest.

convalescent stage

The convalescent stage begins when all clinical signs of illness have disappeared, and continues until the sedimentation rate returns to normal, usually at six to eight weeks after the onset of illness.

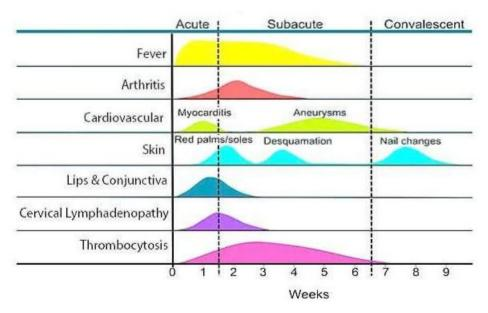

Fig 2: Clinical stages of disease.

2. CASE REPORT

A12 years old male patient, a product of consanguineous marriage, presented with generalized a weakness, Fever. The boy also present chest pain and from 1months back multiple episode of loss of consciousness. The boy had a heart transplant since 1 years back. On physical examination heart sound systolic murmur was present.

On X-ray showing aneurysmal enlargement of the coronary arteries.

In MRI scanning Echocardiogram of a giant aneurysm of the main coronary artery and heart muscle was shown. In the blood report analysis there was a abnormality in WBC count which shows the increase in neutrophil and lymphocytes count.

The patient received antibiotic coarse as first line treatment along with the immune suppressant and Intravenous immunoglobulin (IVIG).

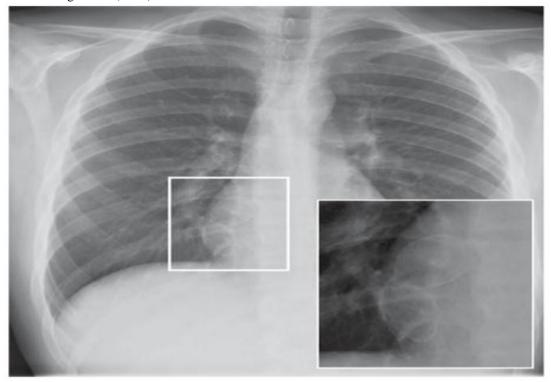

Fig 3: Chest X-ray showing enlarged in heart in child with Kawasaki disease.

3. DISCUSSION

In summary, a 12-year old boy, was diagnosed clinically as a case of Kawasaki disease because of generalized a weakness, Fever and chest pain.

Kawasaki can also affect other parts of the body, including your joints, blood vessels, brain, liver, and ears. A diagnosis of Kawasaki was suspected based on the clinical features, blood test and physical examination. MRI Scan, ECG, X-ray assisted in the diagnosis, Kawasaki syndrome has to be differentiated from other conditions having similar clinical features. The treatment for Kawasaki is essentially include high-dose intravenous immune globulin (IGIV) and high-dose aspirin therapy along with antibiotic therapy. Despite the progressive course of the disease, a correct diagnosis is very important to assist the family with the care taking of the child and genetic counselling should be done to prevent recurrence of the condition in the family.

4. CONCLUSION

Kawasaki disease is an extremely rare multisystem inflammatory disorder, it first described in 1960. It is characterized by The course of the disease can be divided into three clinical phases and the most common sing and symptoms are high fever, inflammation of the mucous membranes of the mouth and throat, a reddish skin rash,

and lymphadenopathy, diarrhea, vomiting, coughing, arthritis, pain and swelling, hepatosplenomegaly, aseptic meningitis, otitis media.

The diagnosis is made on the clinical features and by blood test MRI Scan. Xray assisted in the diagnosis, Kawasaki disease has to be differentiated from other conditions having similar clinical features.

Conflict of interest

The authors declare no conflict of interest

ACKNOWLEDGEMENTS

The authors thank the patient and all those were involved in the management of the patient. We also extend our deepest gratitude Department of Pediatrics of ESIC MC & RC for allowing us to report this study and providing all the facilities to conduct our study successfully.

REFERENCES

- Duan Y, Wang X, Cheng Z, Wu D, Wu L. Application of prospective ECG-triggered dualsource CT coronary angiography for infants and children with coronary artery aneurysms due to Kawasaki disease.
- 2. Harada K. Intravenous gamma-globulin treatment in Kawasaki disease. Acta Paediatr JaponicaCastellino

www.ejpmr.com Vol 8, Issue 7, 2021. ISO 9001:2015 Certified Journal 544

- G, Govoni M, Giacuzzo S, Trotta F. Optimizing clinical monitoring of central nervous system involvement in SLE. Autoimmun Rev, 2008; 7: 297–304. doi: 10.1016/j.autrev.2007.11.022.
- 3. Dietz SM, van Stijn D, Burgner D, et al. Dissecting KawasTuteja N, Tuteja R. Unraveling DNA repair in human: molecular mechanisms and consequences of repair defect. Crit Rev Biol, 2001; 36: 261-90.
- 4. Saundankar J, Yim D, Itotoh B, et al. The epidemiology and clinical features of Kawasaki disease in Australia. Pediatrics, 2014; 133: 1009–14.
- 5. Burns JC, Joffe L, Sargent RA, Glode MP "Anterior uveitis associated with Kawasaki syndrome". *Pediatric Infectious Disease*.: 258doi.
- 6. Chu W.C.Mok G.C.,Lam W.W., Yam M.C., Sung R.Y. Assessment of coronary artery aneurysms in paediatric patients with KD by multidetector row CT angiography: feasibility and comparison with 2D echocardiography, 2006; 1148-1153
- 7. Newburger JW, Takahashi M, Beiser AS, Burns JC, Bastian J, Chung KJ, et al. "A single intravenous infusion of gamma globulin as compared with four infusions in the treatment of acute Kawasaki syndrome". The New England Journal of Medicine, 1991; 324: 1633–39.

www.ejpmr.com Vol 8, Issue 7, 2021. ISO 9001:2015 Certified Journal 545