Case Reports

A rare cause of acute ischaemic stroke due to combined deficiency of protein C and protein S in an infant

*Kallol Bose¹, Sudip Saha², Kuntal Kanti Das³, Chanchal Kundu¹

Sri Lanka Journal of Child Health, 2017; **46**(2): 172-174 DOI: http://dx.doi.org/10.4038/sljch.v46i2.8276

(Key words: Ischaemic stroke, protein C, protein S)

Introduction

Isolated protein C and protein S deficiencies are documented causes of acute ischaemic stroke (AIS) in children¹. However, combined protein C and S deficiency has not been reported in the literature.

Case report

An 11 month-old boy was admitted with left sided hemiparesis and left sided facial weakness without loss of consciousness. He had a history of tonic clonic focal seizures of the left half of the body on day 2 of weakness, lasting for 15 minutes without secondary generalization. Neurological examination showed left sided hemiparesis, left extensor Babinski reflex and upper motor neuron type of facial nerve palsy. General physical examination, including anthropometry and eye examination, was normal. After 5 days, his weakness completely resolved. Family history was negative for thrombosis, heart disease or early death. Brain computerized tomography (CT) on day 2 showed an acute infarct in right middle cerebral artery (MCA) territory involving right fronto-parietal region. Magnetic resonance imaging (MRI) of brain done the next day showed fronto-parietal infarct (Figure 1) and magnetic resonance angiography revealed thrombosis of right sided MCA (Figure 2).

Electrocardiogram was normal. Chest X-ray, echocardiogram and haematological examination including haemoglobin electrophoresis, lipid profile, activated partial thromboplastin time, prothrombin

¹Assistant Professor, ²Associate Professor, ³Senior Resident, Paediatrics, Chittaranjan Seva Sada, India, *Correspondence: subhosrisaha@gmail.com

(Received on 30 September 2015: Accepted after revision on 20 November 2015)

The authors declare that there are no conflicts of interest

Personal funding was used for the project.

Open Access Article published under the Creative

Commons Attribution CC-BY



time and bleeding time were unremarkable. Plasma amino acid, antinuclear antibody (ANA), antineutrophil cytoplasmic antibodies (P-ANCA and metabolic C-ANCA), profile (including homocysteine, ammonia and lactate) and arterial blood gas analysis were normal. Protein C, Protein S, antithrombin III, Factor V Leiden were measured at that time. Protein S level was 39U/ml (1-5 year range 54-118U/ml) and protein C level was 28.7U/ml (1-5 year range 40-92U/ml). The anti-thrombin III level was 116U/ml (range 82- 139U/ml) and fibrinogen level was 191 (range 170-405). Factor V Leiden level was within the normal range. Protein C and S levels of his parents were normal. Patient was treated with low molecular weight (LMW) heparin and oral warfarin with target international normalised ratio (INR) of 2.5-3.5. Fresh frozen plasma was given 12 hourly until Ddimer was normal. After six weeks follow up MRI brain was normal but protein C and protein S levels were still subnormal. Even after 9 months of follow up protein C and protein S levels are still low.

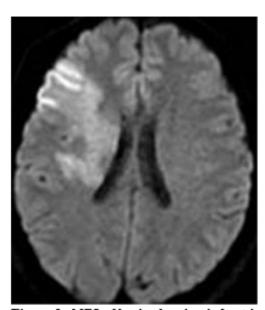

Figure 1: MRI of brain showing infarct in right fronto-parietal lobe

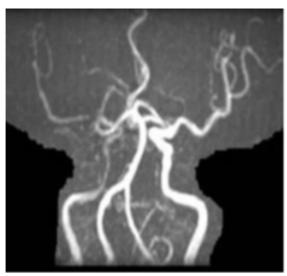

Figure 2: MRA showing blockade of right middle cerebral artery

Discussion

In one study by Engesser L et al. the mean age at the first thrombotic event among 71 patients with heterozygous protein S deficiency was 38 years with a range of 15 to 68 years². However, homozygous protein S deficiency usually presents in the neonate³. In this case report, the patient presented at 11 months of age. Girolami et al. and Sie P et al. first described familial deficiency of protein S as a cause of ischaemic stroke in young people^{4,5}. Proteins C and S are 2 vitamin K-dependent plasma proteins working in concert as a natural anticoagulant system. Activated protein C is the proteolytic component of the complex and protein S serves as an activated protein C binding protein that is essential for assembly of the anticoagulant complex on cell surfaces. The anticoagulant activity is expressed through the selective inactivation of Factors Va and VIIIa⁶. Clinically, patients with protein C and S deficiency are at increased risk for venous thromboembolic disease and occasionally arterial thrombosis can occur⁷⁻⁹. The identification of a prothrombotic factor in children with AIS assists determination of cause and recurrent risk and this might have implications for prevention of systemic thrombosis in that patient and family members¹⁰. In this case the patient presented at an earlier age compared to previously reported cases. Moreover, combined deficiency of both protein C and protein S presenting as AIS has not been reported as yet.

References

- Israels SJ, Seshia SS: Childhood stroke associated with protein C or S deficiency. *Journal of Pediatrics* 1987; 111(4):562-4 http://dx.doi.org/10.1016/S00223476(87)80 122-1
- Engesser L, Broekmans AW, Briet E, et al. Hereditary protein S deficiency: Clinical manifestations. *Annals of Internal Medicine* 1987; 106:677-82. http://dx.doi.org/10.7326/0003-4819-106-5-677 PMid: 2952034
- Pegelow CH, Ledford M, Young J, et al. Severe protein S deficiency in a newborn. Pediatrics1992; 89:674-6. PMid: 1532635
- 4. Girolami A, Simioni P, Lazzaro AR, Cordiano I. Severe arterial thrombosis in a patient with protein S cerebral deficiency (moderately reduced total and markedly reduced free protein S): A family study. *Thrombosis and Haemostasis* 1989; **61**:144–7. PMid: 2526383
- Sie P, Boneu B, Bierme R, Wiesel ML, Grunebaum L, Cazenave JP. Arterial thrombosis and protein S deficiency. *Thrombosis and Haemostasis* 1989; 62:1040. PMid: 2526383
- Esmon CT, Vigano-D'Angelo S, D'Angelo A, Comp PC. Anticoagulation proteins C and S. Advances in Experimental Medicine and Biology1987; 214: 47-54. http://dx.doi.org/10.1007/978-1-4757-5985-3_4
- 7. Harris JM, Abramson N. Evaluation of recurrent thrombosis and hyper-coagulability. *American Family Physician* 1997; **56**: 1591-6, 1601-2. PMid: 9351428
- 8. Yang YY, Chan CC, Wang SS, Chiu CF, Hsu HC, Chiang JH, et al. Portal vein thrombosis associated with hereditary protein C deficiency: a report of two cases. *Journal of Gastroenterology and Hepatology*1999; **14**: 1119-23.

http://dx.doi.org/10.1046/j.14401746.1999.0 2017.x

PMid: 10574141

9. Gupta PK, Ahmed RP, Bhattacharyya M, Kannan M, Biswas A, Kalra V, et al. Protein C system defects in Indian children with thrombosis. *Annals of Hematology* 2005; **84**: 85-8.

http://dx.doi.org/10.1046/j.14401746.1999.0

2017.x

PMid: 10574141

10. DeVeber G, Monagle P, Chan A, et al. Prothrombotic disorders in infants and children with cerebral thromboembolism. *Archives of Neurology* 1998; **55**(12):1539 –43. http://dx.doi.org/10.1001/archneur.55.12.15 39

PMid: 9865798