TECHNICAL NOTE

Reconstruction of the common hepatic artery with right gastro-epiploic graft during Whipple procedure

Rohan Siriwardana¹, Suchintha Tillakaratne¹, Samantha Shilpage², Chathuranga Amaraweera², Bagya Gunathilake¹

- 1 Faculty of Medicine, University of Kelaniya, Sri Lanka.
- 2 Colombo North Teaching Hospital, Ragama, Sri Lanka.

Key words: Whipples; arterial reconstruction; common hepatic artery

Introduction

During a Whipples pancreatico-duodenectomy it was found that the tumour was infiltrating into the common hepatic artery along a length of 2 cm (Figure 1).

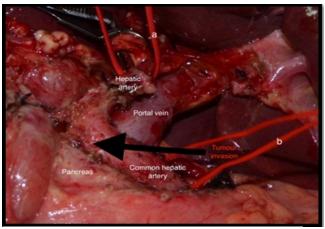

Figure 1. Pancreatic tumour invading the common hepatic artery

The artery was dissected proximally up to the coeliac axis and distally up to the origin of the left and right hepatic artery. A tumour free margin was defined and slung. The invaded

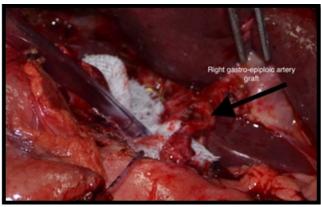

Figure 2. After reconstruction with right gastroepiploic artery graft

Correspondence: Suchintha B Tillakaratne E-mail: suchinthat@gmail.com

http://orcid.org/0000-0002-6499-4644 Received: 01-02-2017 Accepted: 14-02-2017 DOI: http://doi.org/10.4038/sljs.v35i1.8350



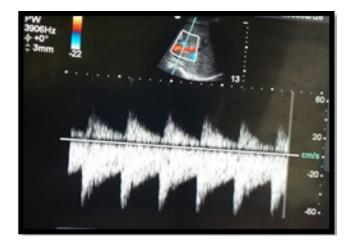

Figure 3. Tri-phasic Doppler flow in hepatic artery after reconstruction

segment was divided after placing fine bulldog clamps. A 3 cm segment of right gastroepiploic artery was dissected and harvested from its origin. Artery was flushed with heparin saline under pressure and dilated. The common hepatic artery was reconstructed with the harvested graft using interrupted 8/0 proline (Figure 2).

The patient recovered unremarkably and was discharged.

Discussion

Vascular resection is demanding and beneficial in selected cases to achieve R0 resection [1]. It has been seen to increase the median survival compared to patients who undergo palliative bypass surgery [2].

Partial wedge resection of the vascular wall is suitable when invasion of the blood vessel is less than 1/3 of the circumference. An artificial or autologous patch may be necessary for repair (3). End to end reconstruction can be done with smaller segment resections.

Previously extra anatomical reconstruction has been described in living donor liver transplantation using right gastroepiploic, right gastric, gastroduodenal, left gastric and splenic artery as the inflow . Similarly this case demonstrates the possibility of using the same as an interposition graft.

All authors disclose no conflict of interest. The study was conducted in accordance with the ethical standards of the relevant institutional or national ethics committee and the Helsinki Declaration of 1975, as revised in 2000.

References

- Bockhorn M, Burdelski C, Bogoevski D, Sgourakis G, Yekebas EF, Izbicki JR. Arterial en bloc resection for pancreatic carcinoma. Br J Surg. 2011;98(1):86-92. https://doi.org/10.1002/bjs.7270
- 2. Gong Y, Zhang L, He T, Ding J, Zhang H, Chen G, et al. Pancreaticoduodenectomy combined with vascular resection and reconstruction for patients with locally advanced pancreatic cancer: a multicenter, retrospective analysis. PLoS One.

- 2013;8(8):e70340. https://doi.org/10.1371/journal.pone.0070340
- Cheung TT, Poon RT, Chok KS, Chan AC, Tsang SH, Dai WC, et al. Pancreaticoduodenectomy with vascular reconstruction for adenocarcinoma of the pancreas with borderline resectability. World J Gastroenterol. 2014;20(46):17448-55. https://doi.org/10.3748/wjg.v20.i46.17448
- Uchiyama H, Shirabe K, Taketomi A, Soejima Y, Ninomiya M, Kayashima H, et al. Extra-anatomical hepatic artery reconstruction in living donor liver transplantation: can this procedure save hepatic grafts? Liver Transpl. 2010;16(9):1054-61.

https://doi.org/10.1002/lt.22119