

A CASE OF MALIGNANT MELANOMA OF THE UTERINE CERVIX

*Mossé Wilfried B. A., Oswald Houessou, Kietga Gael G., Hanan El-Kacemi, Tayeb Kibdani, Sanaa El-Majjaoui and Nouredine Benjaafar

Institut National d'Oncologie de RABAT/ Service de Radiothérapie.

*Corresponding Author: Mossé Wilfried B. A.

Institut National d'Oncologie de RABAT/ Service de Radiothérapie.

Email id: mossleboss2@gmail.com DOI : 10.20959/ejpmr20204-8048

Article Received on 04/02/2020

Article Revised on 24/02/2020

Article Accepted on 14/03/2020

ABSTRACT

Malignant melanoma of the cervix uteri is rare cancer. It constitutes less than 2% of cases of malignant melanoma of the genital tract. We reported a 52 years old woman with a 4-month history of peri-menopausal bleeding and leucorrhea. She had no medical history. The pathology of cervical punch biopsy showed malignant melanoma; the nuclei are frankly enlarged, rounded or oval, rarely irregular and always hyperchromatic with prominent nucleoli. There are some atypical mitoses and important melanic deposits. The final diagnosis was stage IIA1 primary cervical melanoma with involvement of the vaginal wall according to the International Federation of Gynecology and Obstetrics staging system (FIGO). She underwent a total colpohysterectomy expanded to the left lateral wall and the posterior wall of the vagina without pelvic lymph node dissection. The patient further underwent adjuvant fractionated radiotherapy to the pelvis with a dose of 50Gy; 2Gy/ fraction, 5 sessions per week in 5 weeks. In general, the prognosis of primary cervical melanoma is poor, because it is diagnosed at an advanced stage.

KEYWORDS: Uterine cervix, malignant melanoma.

INTRODUCTION

Malignant melanoma of the cervix uteri is rare cancer. It constitutes less than 2% of cases of malignant melanoma of the genital tract.^[1] The vast majority of these cases occur in vulva and vagina; the cervix is a rare site for melanoma.^[2]

The diagnosis is confirmed by histological examination using special staining and by immune his to chemical study.^[3] The treatment is based on experience from cutaneous melanoma. There is no consensus for the treatment due to scarcity.^[4] Radical hysterectomy with regional lymphadenectomy is generally advocated. Malignant melanoma of the cervix uteri has a poor outcome as a consequence of delayed diagnosis and lack of standardized treatment. There is a lack of evidence on the efficacy of postoperative radiation or chemotherapy.^[3]

We report a case of a 52-year-old patient with malignant melanoma of the uterine cervix with a brief review.

CASE REPORT

A 52 years old woman was admitted to the Department of Radiation Oncology of National Institute of Oncology/ Rabat (Morocco) with a 4-month history of peri-menopausal bleeding and leucorrhea. She had no medical history. Her gynecological examination showed a 3 cm budding lesion of the left vaginal wall and uterine cervix with exophytic formations at noon. A colposcopy-guided

cervical biopsy was performed and that tissue was sent to the pathology laboratory for examination. The pathology of cervical punch biopsy showed malignant melanoma; the nuclei are frankly enlarged, rounded or oval, rarely irregular and always hyperchromatic with prominent nucleoli. There are some atypical mitoses and important melanic deposits. The pelvic magnetic resonance imaging (MRI) revealed intravaginal process, fairly well posterior lateralized to the left of the upper 2/3 of the vagina, hypo signal T1, intermediate signal T2, hyper signal diffusion, raised in a heterogeneous way by the contrast medium and measuring 18x19x30 mm (fig. 1).

Whole-body Positron emission tomography-computed tomography (PET-CT) showed a pathological hyper-metabolic mass of uterine cervix with no associated involvement, with SUV max= 12 (fig. 2). An extensive search for a melanotic lesion including skin and eye was performed to verify the primary site of melanoma, but we could not find any primary site of the melanoma.

Therefore, the final diagnosis was stage IIA1 primary cervical melanoma with involvement of the vaginal wall according to the International Federation of Gynecology and Obstetrics staging system (FIGO).

She underwent a total colpohysterectomy expanded to the left lateral wall and the posterior wall of the vagina without pelvic lymph node dissection. A histologic examination revealed a 3.5x2.5-cm-sized malignant

melanoma infiltrating the left hemi-cervix and the posterior wall of the vagina, located 2 cm from the vaginal surgical limit. She further underwent adjuvant

fractionated radiotherapy to the pelvis with a dose of 50Gy; 2Gy/ fraction, 5 sessions per week in 5 weeks.

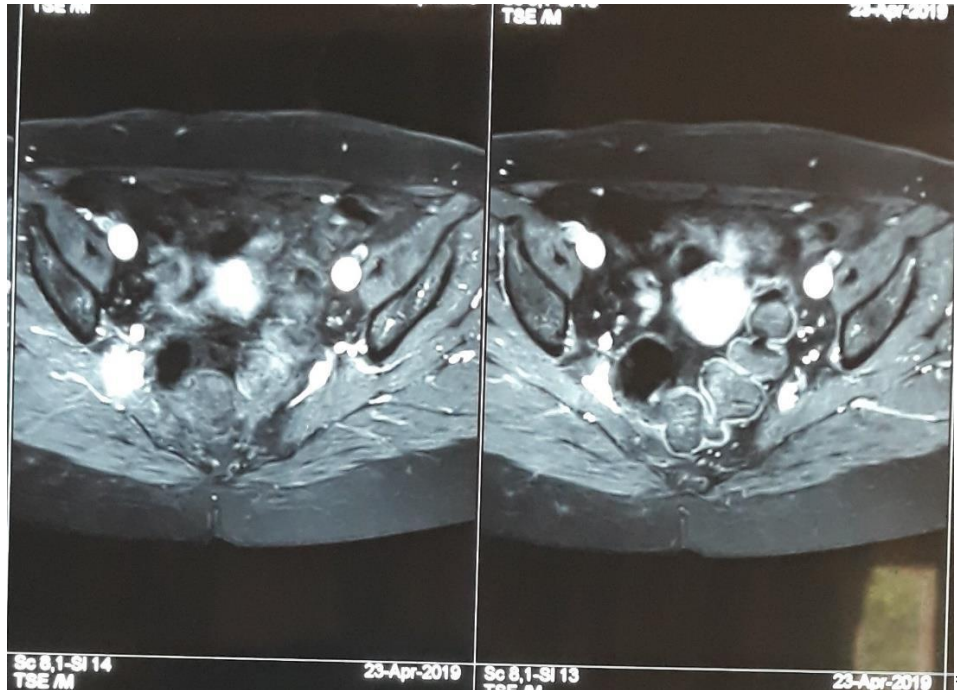

Figure 1: MRI aspect showing the left lateral cervicovaginal process. heightened in a heterogeneous way by the contrast product.

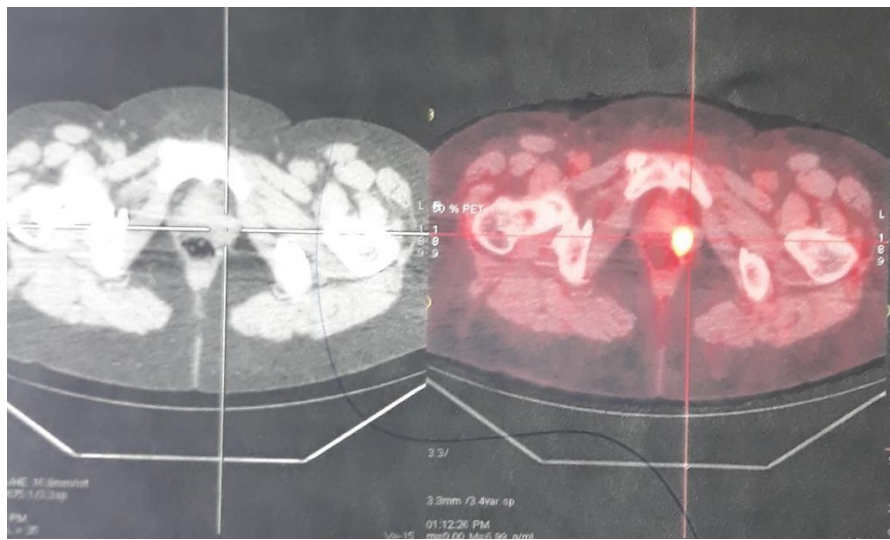

Figure 2: Pathological hypermetabolic tissue mass (SUV max = 12) in uterine cervix.

DISCUSSION

Malignant melanomas of the cervix uteri are an extremely rare disease that origin from the cervical melanocytic cells, less than 100 cases where described in the world.^[5] Diagnosis is determined by gynecological examination, histological results, and immune his to chemical staining. Before the diagnosis of cervical melanoma, it's important to ensure that there is no melanoma lesion elsewhere. Melanoma in the uterine cervix may be melanotic or amelanotic and half of the melanomas are amelanotic.^[6] The diagnosis of

amelanotic melanomas may be difficult due to the absence of pigment. In our case, the presence of pigment made the diagnosis easier. Norms and Taylor^[7] have suggested the following diagnostic criteria:

1-the presence of melanin in the normal cervical epithelium 2-the absence of melanoma elsewhere in the body 3- the demonstration of the junctional change in the cervix; 4- the metastases according to the pattern of cervical carcinoma.

The clinical presentation and spread pattern of malignant

melanoma of the cervix uteri are similar to that of cervical carcinoma and the FIGO staging system has been accepted by most researchers.^[5,6,8,9] The most frequent symptoms of malignant melanoma of the cervix uteri are vaginal bleeding, vaginal discharge, abdominal pain, dyspareunia, and post-coital bleeding.^[10] The symptom at the presentation of our patient was vaginal bleeding and leucorrhœa.

There is no consensus on optimal management strategy malignant melanoma of the cervix uteri due to the rarity of the lesion. The most common mode of treatment in literature is surgery, including radical hysterectomy, pelvic lymphadenectomy, and partial vaginectomy.^[11] There is a lack of evidence on the efficacy of postoperative radiation or chemotherapy.^[9] Malignant melanoma of the cervix uteri is considered a radio-resistant tumor. RT applied as an adjuvant, preoperative and palliative treatment in some case reports.^[12] Adjuvant pelvic radiotherapy might be applied to patients with unsatisfactory surgical resection, infiltrated parametria and involved lymph nodes.^[13] Our patient underwent total colpophysterectomy expanded to the left lateral wall and the posterior wall of the vagina without pelvic lymph node dissection with adjuvant radiotherapy to the pelvic.

The overall prognosis for this kind of cancer is very poor because diagnosis is usually made at an advanced stage and the tumor is highly aggressive as both local recurrence and widespread metastases.^[3] The 5-year survival rate after radical hysterectomy is not exceeding 40% in stage 1 and reaching only 14% in stage 2.^[8] The reported survival time ranges from 6 months to 14 years, 90% of the reported patients with follow-up data have been died of their diseases, within 2-3 years of presentation.^[14] The disease can take a fulminant course with the development of distant metastasis or may remain quiescent for a few years, manifesting elsewhere in the body later.^[15] Six month after her treatment our patient have a good response and good local control.

CONCLUSION

Malignant melanoma of cervix uteri is a rare form of melanoma with a poor prognosis, because it is diagnosed at an advanced stage. Surgery is the mainstay of treatment for localized disease while chemotherapy and radiotherapy are appropriate for women with advanced disease or recurrent melanoma of the cervix uteri.

REFERENCES

1. Hemalatha A, Umarani M, Shashikumar S. Primary malignant melanoma of uterine cervix: A rare occurrence. *Int J Med Res Health Sci.*, 2013; 2(4): 989.
2. Yücesoy et al. - 2009 - Primary malignant melanoma of the cervix report o.pdf [Internet]. [cité 10 août 2019]. Disponible sur: <https://www.gulserenyucesoy.com/tr/files/download/p1d7cb8fpg1icrm9d1lcul1nt12uqd.pdf>

3. Yun NR, Park JW, Park JH, Choi SJ, Hwang SO. Primary malignant melanoma of the uterine cervix: A case report. *Korean J Obstet Gynecol*, 2012; 55(5): 343.
4. Yuan G, Wu L, Li B, An J. Primary malignant melanoma of the cervix: Report of 14 cases and review of literature. *Oncotarget*. 18 avr, 2017; 8(42): 73162-7.
5. Pusceddu S, Bajetta E, Carcangiu ML, Formisano B, Ducceschi M, Buzzoni R. A literature overview of primary cervical malignant melanoma: An exceedingly rare cancer. *Crit Rev Oncol Hematol*. févr, 2012; 81(2): 185-95.
6. Noguchi T, Ota N, Mabuchi Y, Yagi S, Minami S, Okuhira H, et al. A Case of Malignant Melanoma of the Uterine Cervix with Disseminated Metastases throughout the Vaginal Wall [Internet]. *Case Reports in Obstetrics and Gynecology*. 2017 [cité 14 juill 2019]. Disponible sur: <https://www.hindawi.com/journals/criog/2017/5656340/>
7. Norms HJ, Taylor HB. Melanomas of the Vagina. *Am J Clin Pathol.*, 1 oct 1966; 46(4): 420-6.
8. Clark KC, Butz WR, Hapke MR. Primary malignant melanoma of the uterine cervix: case report with world literature review. *Int J Gynecol Pathol Off J Int Soc Gynecol Pathol*, juill 1999; 18(3): 265-73.
9. Cantuaría G, Angioli R, Nahmias J, Estape R, Penalver M. Primary Malignant Melanoma of the Uterine Cervix: Case Report and Review of the Literature. *Gynecol Oncol*, 1 oct 1999; 75(1): 170-4.
10. Lee JH, Yun J, Seo J-W, Bae G-E, Lee J-W, Kim SW. Primary malignant melanoma of cervix and vagina. *Obstet Gynecol Sci.*, sept 2016; 59(5): 415-20.
11. Gupta M. Malignant melanoma of cervix. *Case Rep.*, 28 nov 2016; 2016: bcr2016217970.
12. Sugiyama VE, Chan JK, Kapp DS. Management of melanomas of the female genital tract: *Curr Opin Oncol*, Sept 2008; 20(5): 565-9.
13. Piura B. Management of primary melanoma of the female urogenital tract. *Lancet Oncol*, oct 2008; 9(10): 973-81.
14. LIU Z, WANG H, ZHANG X, XU Q. Primary malignant melanoma of the cervix: A case report. *Oncol Lett.*, Déc 2014; 8(6): 2661-3.
15. Duggal R, Srinivasan R. Primary amelanotic melanoma of the cervix: case report with review of literature. *J Gynecol Oncol*, 2010; 21(3): 199-202.