

# EUROPEAN JOURNAL OF PHARMACEUTICAL AND MEDICAL RESEARCH

www.ejpmr.com

<u>Research Article</u> ISSN 2394-3211 EJPMR

# BIOCHEMICAL, ELECTROLYTES AND KIDNEYS HISTOLOGY OF STREPTOZOTOCIN INDUCE-DIABETIC RATS EXPOSED TO HYDROMETHANOLIC LEAF EXTRACT OF *CNIDOSCOLUS ACONITIFOLIUS* (EUPHORBACAEA)

# <sup>1\*</sup>Weleh, I. Iyke, (PhD), <sup>2</sup>Weleh, I. Esther, (MBBS) <sup>3</sup>Green. I. Kinikanwo (MBBS)

<sup>1</sup>Department of Human Physiology, Faculty of Basic Medical Sciences, College of Health Sciences, University of Port Harcourt.

<sup>2</sup>Department of Surgery, Faculty of Clinical Sciences, College of Health Sciences, University of Port Harcourt. <sup>3</sup>Department of Obstetrics and Gynecology, Faculty of Clinical Sciences, college of Health Sciences, University of Port Harcourt.

#### \*Corresponding Author: Weleh, I. Iyke, (PhD)

Department of Human Physiology, Faculty of Basic Medical Sciences, College of Health Sciences, University of Port Harcourt.

Article Received on 21/10/2021

Article Revised on 11/11/2021

Article Accepted on 30/11/2021

#### ABSTRACT

The aim of this study is to evaluate the biochemical, electrolyte and kidneys histology of Streptozotocin induced diabetic rats exposed to hydromethanolic leaf extract of *CnidoscolusAconitifolius*. Thirty Wistar rats weighing about 190g were randomly divided into six (6) groups of five (5) animals each, diabetes was induced intraperitonially using streptozotocin 60mg/bw. Group 1 served as negative control (non- diabetic) and received normal chow and water *ad libitum*, group 2: served as positive control group (diabetic group) and received no treatment, group 3 received 10mg/kg body weight of glibenclamide; groups 4, 5 and 6 received 100mg/kg bw, 150mg/kg bw and 200mg/kg bw of extracts of *Cnidoscolusaconitifolius* respectively orally for 28days. Animals were sacrificed and blood samples collected for biochemicalanalysis using standard method , data analysed using SPSS version 20 and ANOVA for comparison, the kidneys collected for histopathological studies. The result shows significant (p<0.05) decrease in the serum concentration of sodium, chloride, bicarbonate and increases in the concentration of potassium, urea and creatinine. The histopathological study shows alterations in the cytoarchitecture of the renal tissues. Conclusively, the plant have the potency to disrupt the renal functions by altering the biochemical, electrolyte and histology of the kidneys.

KEYWORDS: CnidoscolusAconitifolius, biochemical, electrolytes, Streptozotocin.

## INTRODUCTION

The efficacy of plant is widely as a result of the presence of phytochemicals contained in different parts of plants. Physiologic effects and potential therapeutic properties of plants are due to various phytochemicals. Some of these plants may display effect on the biochemical, electrolytes and histology of the kidneys of rats in diabetic state exposed to cnidoscolus aconitifolius. Herbal plants are being increasingly utilized to treat a large variety of clinical diseases,<sup>[1]</sup>, and some causing very grave danger unknowingly to humanity. So many drugs used today are of plant origin, higher plant source of medicinal compound continue to play a prominent role in the maintenance of human health since cosmogony.<sup>[2]</sup> Many phytochemicals have been identified as components of food and more are still being studied.<sup>[3]</sup> Phytochemicals of greater importance are plant steroids, flavonoids, tannins, saponins, glucosides and alkaloids. The Kidneys are paired bean shaped organs that is anatomically situated at the inferior and posterior part of the abdomen. These organs serve several essential regulatory roles in most animals,

including vertebrates and some invertebrates. They are essential in the urinary system and also serve homeostatic functions such as the regulation of electrolytes, maintenance of acid-base balance, and regulation of blood pressure (via maintaining salt and water balance). Electrolytes are compounds which when dissolved in a liquid, will conduct electricity. They form positively charged ions (cations) and negatively charged ions (anions). They help to maintain the stability of body fluid. The electrolytes found in the body fluid include sodium, potassium, calcium, chloride, bicarbonate etc. Some of the biochemical parameters are creatinine, urea and bilirubin.<sup>[4]</sup> Diabetes is a metabolic disorder in which the body does not produce or adequately utilize insulin. It causes a disturbance in carbohydrates, protein and lipid metabolism and some complications. Diabetes mellitus has become a common disease, so prevalent in the world affecting all ages in developed and developing countries.<sup>[5]</sup> The prevalence of diabetes mellitus in some countries has reached 2-3% of the total populations and in Africa, especially, in Nigeria it is on the increase.<sup>[6]</sup>

Cnidoscolusaconitifolius is a perennial shrub of the family Euphorbiaceae commonly found in the tropics. It is commonly eaten as a vegetable in soup condiments in south western Nigeria, where it is called 'Iyana apaja'' and "Efo Jerusalem", in the Niger Delta is known as " hospital too far" due to its multifaceted traditional uses.<sup>[7]</sup> It has been demonstrated to contain muslin, saponins, phlobotannins and phenols, cardiac glycosides.<sup>[8]</sup> Chaya consumption has become popular amongst Nigerians and the Hispanic populations in the southern Texas Florida. The nutritional value of Cnidoscolus aconitifolius is very rich when compared with other vegetables.<sup>[9,10]</sup> High fiber content and antibacterial activities of Cnidoscolus aconitifolius have been reported.<sup>[11]</sup> Apart from antibacteria activities, the ameliorative effect of the Cnidoscolus aconitifolius on anaemia and increased erythrocyte osmotic fragility induced protein energy malnutrition has also been reported.<sup>[12]</sup>

Chaya is a food plant; it has been used therapeutically for some ameliorative effect on fasting blood glucose (diabetes)<sup>[13]</sup>, arteriosclerosis, gallstone and high cholesterol. It is also believed that Cnidoscolus *aconitifolius* cleans the circulatory system, stimulates lactation; improve digestion.<sup>[14]</sup> The effects on reproductive system and liver enzymes have also been studied.<sup>[15]</sup> Despite gamut of work done on *Cnidoscolus* aconitifolius, scanty literature is available on the biochemical, electrolytes and renal histology of streptozotocin induced diabetic rats exposed to hydromethanolic leaf extracts of Cnidoscolus aconitifolius. Hence this study therefore aims at scientifically studying the biochemical, electrolyte and renal histology of streptozotocin induced-diabetic rats exposed to hydromethanolic leaf extract of Cnidoscolus aconitifolius.

## MATERIALS AND METHODS Plants materials and Authentification

Fresh leaves of *Cnidoscolus aconitifolius* were obtained from a garden at Seventh day Adventist church, Choba, Port Harcourt, Rivers State and were identified by Dr. N.E Edwin-Wosu of the Department of Plant Sciences and Biotechnology University of Port Harcourt Rivers State, Nigeria with reference number UPH/PSB/015.

# **Extraction of plants**

Fresh leave of *Cnidoscolus aconitifolius* were air dried and pulverized with electric grinding machine into powder weighing 150g. Hydromethanolic (1/4) extraction was obtained using Soxhlet extractor (model no. 3567, Austria). The obtained extract was filtered using Whatmann no 1 filter paper and filtrate was concentrated under reduced pressure in vacuum at  $45^{\circ}$ C, using evaporator (Gallenkamp, UK). The residues were dried to a constant weight at  $45^{\circ}$ C, the extract stored at  $4^{\circ}$ C.

### **Experimental Design**

Thirty six Wistar rats with average weight of 180g were randomly assigned into six groups of six (6) animals each. Group 1: served as negative control (non-diabetic group) and received normal chow and water ad libitum, group 2: served as positive control group (diabetic group) and received no treatment, group 3 received 10mg/kg body weight of glibenclamide; a known antidiabetic drug, group 4, 5 and 6 served as experimental groups and received 100mg/kg bw, 150mg/kg bw and 200mg/kg bw of Hydromethanolic leaf extracts of Cnidoscolus aconitifolius respectively via oral for 28days after been induced with diabetes using streptozotocin (STZ). Principles of laboratory animals care (NIH publication no 85, revised 119, 1985) were adhered to as well as specific national laws applicable (Iwuji and Nwafor 2014). At the end of the extract administration, animals were anaesthetized using 25% urethane at the dose of 0.6ml/100g bw intraperitoneally; blood sample collected for laboratory determination of serum biochemical and electrolyte level and kidneys harvested for histology.

#### **Induction of Diabetes in Rats**

The induction of diabetes using streptozotocin (STZ) was done as described by (Weleh *et.al* 2018).

# ELECTROLYTES ASSAY

#### **Determination of sodium (Na<sup>+</sup>)**

The method is based on modification of those first described by Manuna and Trinder in which sodium is precipitated as the triple salt, sodium magnesium Uranyl acetate, with excess uranium then being reacted with ferrocyanide, producing a chromophore whose absorbance varies inversely as the concentration of sodium in the test specimen.

## **Determination of potassium**

The amount of potassium is determined by using sodium tetraphenylboron in a specifically prepared mixture to produce a colloidal suspension. The turbidity of which is proportional to potassium concentration in the range of 2-9mEq/l.

## **Determination of Bicarbonate**

The method is titrimetric method, where carbondioxide  $(CO_2)$  is released from plasma bicarbonate with dilute Hydrochloric acid, excess is titrated against sodium hydroxide using phenyl red as an indicator.

## Determination of chloride ion

Chloride ion reacts with Mercurious Thiocyanate to form mercury perchlorate and Thiocyanate which forms a red complex with ferric ions in the presence of Nitric acid.

#### **Determination of Urea**

The principle of urea determination is that serum urea is hydrolyzed to ammonia in the presence of urease. The ammonia is then measured photometrically by Berthelot's reaction.

### **Determination of Creatinine**

The method is colorimetric, creatinine in alkaline solution reacts with picric acid to form a coloured complex whose amount formed is directly proportional to the creatinine concentration.

### **Histological Analysis**

Animal sacrifice was done under aneasthesia with chloroform vapour and the kidneys were harvested and processed for histological assay.

The processed organs from all groups were fixed in 10% formaldehyde, the tissue processing was done using routine paraffin wax processing technique and the prepared  $5\mu$  thick section were mounted on slides and stained with H&E.

### Statistical Analysis

The data were expressed as the standard error of mean (SEM) and subjected to statistical analysis using Standard Package of Social Science (SPSS) version 20.0, comparison were made between the two controls and the experimental groups using one way analysis of variance (ANOVA). Values were considered statistically significant at (p<0.05).

### RESULTS

All results obtained from the study were presented in tables and expressed as Mean plus/minus Standard error of Mean. ( $M\pm$ SEM) as below.

Parameters	Group 1	Group 2	Group 3	Group 4	Group 5	Group 6
Sodium ion (mmol/l)	137.4±1.5	114.6 $\pm 1.2^{a}$	$118.4 \pm 1.7^{a}$	$123.6 \pm 1.5^{ab}$	$127.3 \pm 1^{ab}$	$98.5 \pm 1.6^{ab}$
Potassium ion (mmol/l)	5.3 <mark>±</mark> 1.4	$3.0\pm 3.3^{a}$	$3.4\pm5.1^{ab}$	$3.8 \pm 3.3^{ab}$	4.4 <b>±5</b> .2 <sup>ab</sup>	9.2 <b>±4</b> .2 <sup>ab</sup>
Chloride ion (mmol/l)	57.4 <u>±</u> 0.9	$45.1 \pm 0.4^{a}$	$47.8 \pm 0.5^{a}$	$44.5 \pm 0.8^{a}$	$41.8 \pm 0.7^{ab}$	$38.7 \pm 0.3^{ab}$
Bicarbonate ion (mmol/l)	28.0 <u>+</u> 1.5	20.4 <b>±0.9</b> ª	22.1 <b>±0.9</b> ª	22.8 <b>±0.4</b> ª	19.6 <mark>±0.5</mark> ª	17.8±0.5 <sup>ab</sup>
Urea (mmol/l)	3.9±0.4	10.4 <mark>±0.6</mark> ª	$8.6 \pm 0.5^{a}$	$8.3 \pm 0.1^{a}$	7.1±0.3 <sup>ab</sup>	$2.7 \pm 0.9^{ab}$
Creatinine (µmol/l)	71.6± <b>5.1</b>	54.1 <mark>±0.9</mark> ª	$57.6 \pm 0.2^{ab}$	$58.2 \pm 4.2^{ab}$	$61.7 \pm 2.4^{ab}$	90.8 <b>±3.9</b> <sup>ab</sup>

Table 1: Effect of CnidoscolusAconitifolius on Creatinine, Urea and Electrolytes.

Data are expressed as Mean  $\pm$  SEM, n=5, a significantly different from negative control, b significantly different from positive control group (p<0.05)

Fig 1: shows photomicrograph of negative control group kidneys, the kidneys manifested normal cyto architecture with glomerular tuft, renal tubules and Bowman's capsule, while fig 2: shows the kidneys of the group 2 animals that were diabetic but not treated and serves as the positive group, it manifested mildly distorted renal morphology with partitioned glomerular tuft, collapsed renal tubules and patent Bowman's capsule. Fig 3 shows the histology of the group 6 animals that received 200mg/kg of *Cnidoscolus Aconitifolius* manifested distorted renal morphology with partitioned glomerular tuft; total collapsed renal tubules and occluded Bowman's capsule.

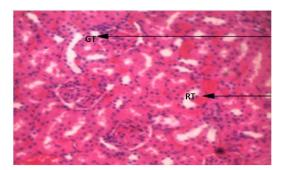

Fig 1: Photomicrograph of kidneys tissue Mag (X400) H&E stain Group 1 control (non-diabetic). Showing

normal kidneys architecture, manifesting with glomerular tuft (GT), renal tubules (RT) and Bowman's capsule (BC).

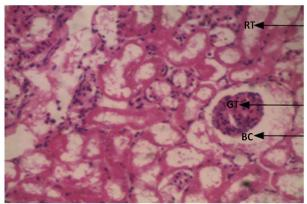

Fig 2: Photomicrograph of kidneys tissue Mag (X400) H&E stain Group 2 (Diabetic+non treatment). Showing mildly distorted kidneys architecture, manifesting with partitioned glomerular tuft (GT), collapsed renal tubules (RT) and patent Bowman's capsule (BC).

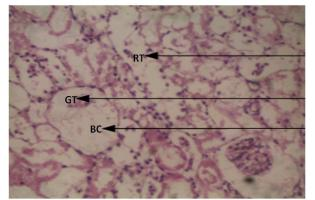

Fig 3: Photomicrograph of kidneys tissue Mag (X400) H&E stain Group 6 (diabetic+ 200mg/kgC.A). Showing distorted kidneys architecture, manifesting with partitioned glomerular tuft (GT), collapsed renal tubules (RT) and occluded Bowman's capsule (BC).

## DISCUSSION

Diabetes mellitus is a metabolic disease characterized by numerous disorders that alter the metabolism of carbohydrates, fat and protein. Diabetes and its complications are major problem in the world populations. It has defiled modern medicines like bignuamides, sulphonylureas and thiozolindines.<sup>[13]</sup>

Alternative medicines, particularly, herbal medicines with rich source of natural products have been widely used for the treatment of diabetes mellitus around the world with less known scientific bases.

This study highlights the effect of hydromethanolic leaf extract of *Cnidoscolus Aconitifolius* on biochemical, electrolytes and histology of the kidneys in a streptozotocin induced diabetic rats. Streptozotocin is a glucosamine nitrosurea compound, after uptake into the body cells is split into glucose and methyl nitrosurea moiety. Methlynitrosurea, due to its alkylating properties, modifies biological macromolecules, fragments DNA and destroys beta cells, causing insulin-dependent "streptozotocin diabetis.<sup>[15]</sup>

The study reveals alterations in some renal electrolytes, urea and creatinine, electrolytes play pertinent roles in several biological processes which include acid-base balance, controlling of body fluid levels, coagulation, muscle contraction and nerve conduction.<sup>[16]</sup> Electrolytes homeostasis is maintained within the limits and must be kept at standard level for normal physiological functions.

There were significant decrease in sodium, chloride and bicarbonate ions when compared to the diabetic group and concomitant decrease in the experimental group compared with both negative and positive control groups, there was decrease in potassium in the diabetic group and significant increase in the concentration of serum potassium in the experimental group. There was significant increase in serum creatinine when compared with the control group; this is similar with the work of Oluwatosin<sup>[17]</sup>, but in variance with works by Achi *et al.*,<sup>[18]</sup> The difference could be the medium of extraction or concentration of the *cnidoscolus aconitifolius*. *Cnidoscolus aconitifolius* could have phytochemical components with ability to combine with proteins of the kidneys tubular epithelium, thus, producing Reactive Oxygen Specie. The phytochemical component could also damage juxtaglomerular apparatus due to which renin secretion gets reduced, thus, causing aldosterone reduction which may result in electrolytes imbalance.<sup>[15]</sup>

The histopathology in the study reveals renal necrosis of the tubular epithelia cells. progressive glomeruloangiosclerosis, disintegration of cellular membrane; this is in variance with a report by<sup>[19]</sup>, who reported that aqueous leaf extract of the plant did not show any degenerative changes in the histology of kidneys. Our result is therefore an indication of renal damage by the hydromethanolic extract of Cnidoscolus Aconitifolius. Our study is similar with an earlier report by Oluwatosin<sup>[17]</sup> who reported that tubular necrosis and presence of protein cast in the tubular lumen and interstitial congestion. The reason for the difference could be as a result of medium used for extraction.

### CONCLUSION

*Cnidoscolus aconitifolius* as a perennial plant is mostly used as vegetables. The study has shown that hydromethanolic extract of *Cnidoscolus Aconitifolius* has potency to alter electrolytes, biochemical and histology of the kidneys and we therefore, recommend that further studies be carried out on the fractionalization and individual study of the phytochemical constituents to ascertain the constituents that is responsible for this deleterious effect on physiological processes and tissue damage.

#### ETHICAL APPROVAL

Animal Ethic approval was sought to carry out this study. The research was approved by the Ethics Committee of the Centre for Research Management and Development of our University.

#### **COMPETING INTEREST**

Authors have declared that no competing interest exists.

#### REFERENCES

- 1. Mordi Joseph, UzuegbuUgochukwu, NwangwaEze, Okunima Ambrose. Effect of the dry aqueous leaf of cnidoscolusaconitifolius on blood alcohol clearance in rabbits. Journal of Natural Sciences Research, 2013; 3(5): 91-96.
- 2. Oyagbemi AA, Odetola AA. Hepatoprotective effects of ethanolic extract of Cnidoscolus Aconitifolius on paracetamol-induced hepatic damage in rats. Pakistan Journal of Biological Sciences, 2010; 13(4): 164-169.

- 3. Sakpa, Christain Lucky, Uche-Nwachi, O.Edward. Histological effects of leaf extract of Chaya (CnidoscolusAconitifolius) on the Testes and epididymis of adult wistar rats.Journal of Biomedical Sciences, 2014; 13(1): 120-128.
- Burton D. Rose, Helmut G. Rennke Renal Pathophysiology–the essential. Lippincott Williams & Wilkins, 1994.
- 5. Amos AF, McCarthy DJ. The rising global burden of diabetes mellitus and its complication estimates and projection for the year, 2010; 14: 57-59.
- Mbaya JC, Borniface F, Nagati. Guidelines for the management of NIDDM in Africa in a Consensus Document, NOVO, HOR disk A/SVoluliagment, Greece, 1996; 1-37.
- Kuti JO, Kuti HO. Proximate composition and minimal content of two edible specie of cnidoscolus (tree spmacB) plants food Human Nutrition, 1999; 53(4): 273-283.
- 8. Weleh Ikechukwu Iyke, Nwafor Author, Njoku Bestman, Nwoke Kyrain Uchenna and Deebii Numbara. Investigation of Phytocomponents and Hypoglycaemic Effect of Hydromethanolic leaf Extract of Cnidoscolus Aconitifolius (Spinach Tree) in Streptozotocin induced-DiabeticWistar Rats. Journal of Complementary and Alternative Medical Research, 2018; 5(3): 1-9.
- 9. Ranhotra GS, Gelorth JA, Leinen SD, Vinsa MA, Lorenz KJ Nutritional profile of some edible plants from Mexico. Journal of Food Composition and Analysis, 1998; 11(4): 298-304.
- Booth S, Johns T, Lopez Palacious CY. Factors influencing the dietary intake of indigenous leafy greens by kekchi people of Alta Verapaz, Guatemala. Eiol Food Nutrition, 1993; 31: 127-145.
- Awoyinka AO, Balogun IO, Ogunmowo AA Phytochemical screening and in vitro bioactivity of *Cnidoscolusaconitifolius* (Euphorbiacaea). Journal of Medicinal Plants Research, 2007; 19130: 063-065.
- 12. Kuti, JO, Torres, ES. Potential nutritional and health benefits of spinach (*cnisdoscoluschayamansa*) program in New Crops, American Society of Horticulture Science Press, 1996.
- Weleh, Ikechukwu Iyke. Green, I. Kinikanwo, Njoku, Bestman and Oriji, Vadunume Kingsley. Reproductive Effects of Hydromethanolic Leaf Extract of Cnodoscolusaconitifolius(Euphorbiacaea) in streptozotocin induced diabetic Rats. Journal of Pharmaceutical Research International, 2018; 23(4): 1-8.
- Oyagbemi AA, Odetola AA, Azeez OI. Ameliorative effects of *cnidoscolus aconitifolius* on anaemia and non-osmotic fragility induced by protein energy malnutrition. African journal of Biotechnology, 2008; 7(11): 1721-1726.
- 15. Ikechukwu I. Weleh and Friday Saronne. Effects of Hydromethanolic Extract of *Cnidoscolusaconitifolius* (Buphorbiacaea) on Body Weight, Some Liver Enzymes and Histology in

Diabetic Wistar Rats. International Journal of Research and Scientific innovation, 2009; 190-194.

- Okediran B. Samuel, Sanusi F and Suleiman K Yusuf. Electrolytes alterations in some organs due to lead exposure. Advances in clinical toxicology, 2019; 4(1): 000150.
- Oluwatosin A. Adaramoye and Adekunbi Aluko. Methanolic Extract of *Cnidoscolus Aconotifolius* Attenuates Renal Dysfunction induced by chronic Ethanol Administration in Wistar rats. Oxford University press, 2010; 46(1): 4-9.
- Achi Ngozi, Ohaeri Christopher, Ijeh Ifeoma, Eleazu Chinedum, Igwe Kalu.,Onyeabo Chima. Ameliorative Potentials of Methanol fraction of *Cnidoscolus aconifolius* on some haematological and biochemical parameters in stretozotocin diabetic rats, Journal of Endorine, Metabolic & Immune Disorders-Drug targets, 2018; 8(6): 637-645.
- 19. Adekemi DA, Tijani AA, Adeniyi TD, Olajide JO. Some of the effects of Aqueous leaf Extract of *Cnidoscolus Aconitifolius* (Euphorbiacaea) on the morphology and Histology of the kidneys and Liver of SpraqueDawley Rats. Tropical Journal of Health Sciences, 2011; 18(1).